JFARMS General Big Stuff

Photos @ 24 Months *(12 months still to grow)* AKC: WS53037501 – ACA PA-ABA-1755695-001 – DOB 02-12-2016



Photos @ 24 Months *(12 months still to grow)*



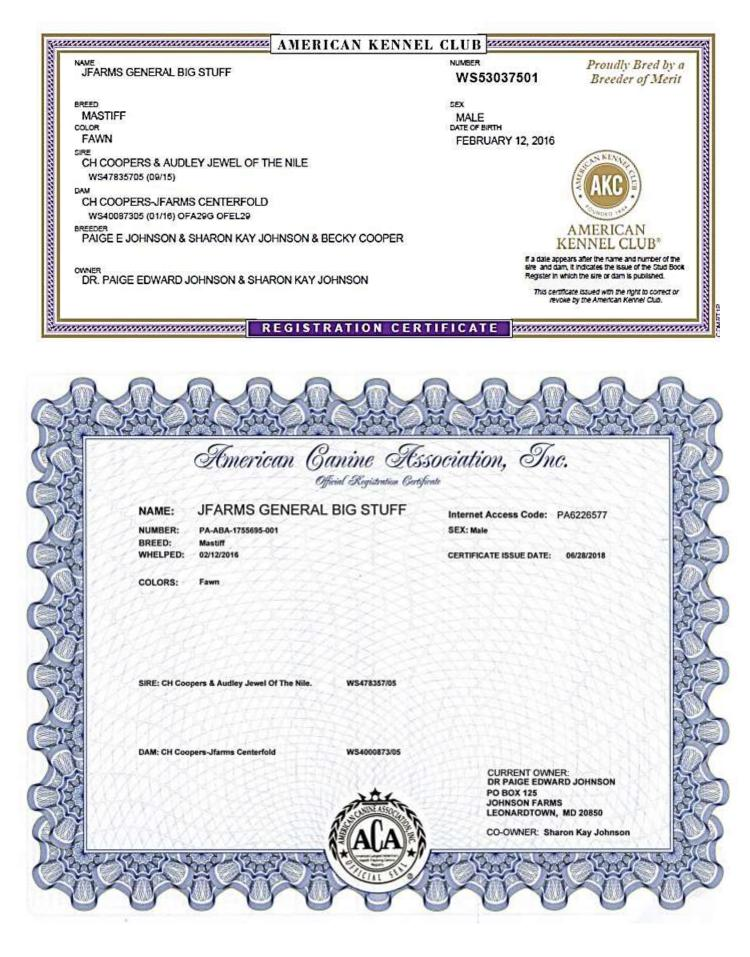

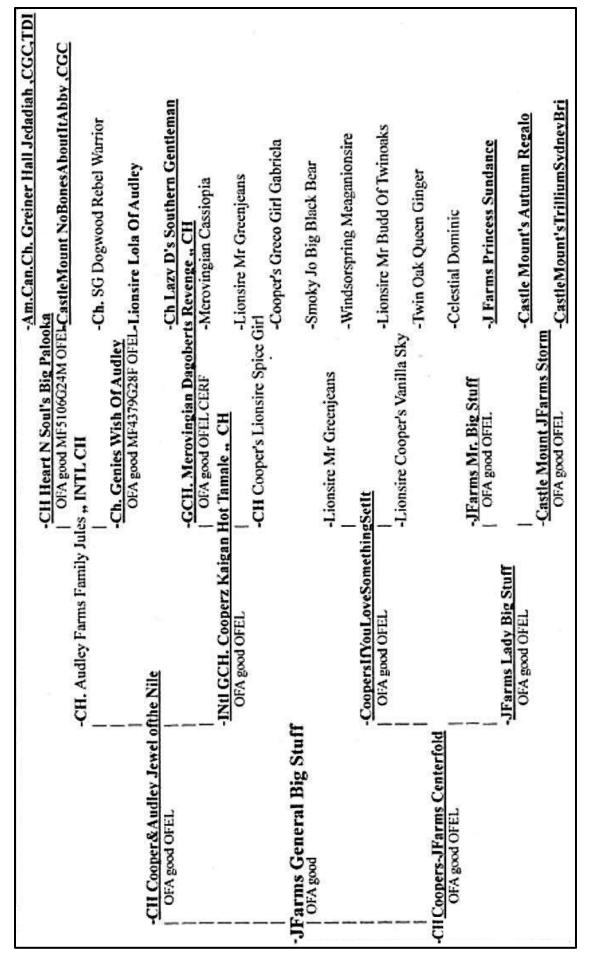

AKC DNA PROFILE





June 25, 2018

PAIGE JOHNSON P. O. BOX 125 LEONARDTOWN MD 20650

Letter of DNA Analysis

Breed: Mastiff Sex: Male Date of Birth: 12-FEB-16 ID #: 956000004202143 Date of Analysis: 22-JUN-18 AKC #: WS53037501 AKC Name: Jfarms General Big Stuff Owner(s): Paige Johnson, Sharon Johnson

DNA Profile #: V854750

The following genotype uniquely represents the Neogen Corporation genetic identity of the dog named herein:

Neogen #: 854750

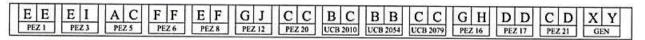

Mark Dunn, AVP, Registration Development American Kennel Club

Stewart Bauck, General Manager GeneSeek Neogen Corporation

Orthopedic Foundation for Animals Genetic Testing

		JFARMS	GENERAL BIG S	
Registration	WS53037501 (AKC)	Sire:	WS47835705	
Breed	MASTIFF	Dam	WS40087305	
Sex:	м	*Titles		
Color	FAWN	CHIC #	N/A	
Birthdate	Feb 12 2016	Addtl. Reg. #		
DNA Profile:				24

OFA Number	Registry	Test Date	Report Date	Age (mos)	Final Conclusion
MF-PA2965/14M/P-VPI	PATELLA	Apr 20 2017	May 4 2017	14	NORMAL - PRACTITIONER
MF-TH1722/14M-VPI	THYROID	Apr 20 2017	May 2 2017	-14	NORMAL
MF-CMR664/14M-PI	CANINE MULTIFOCAL RETINOPATHY	May 3 2017	May 16 2017	14	NORMALICLEAR
MF-PRA1646/14M-PI	PROGRESSIVE RETINAL ATROPHY	May 3 2017	May 16 2017	14	NORMAL/CLEAR
MF-EYE547/23M-VPI	EYES	Feb 7 2018	Feb 27 2018	23	NORMAL
MF-9478G24M-VPI	HIPS	Feb 12 2018	Mar 19 2018	24	GOOD
MF-CY164/27M-PI	CYSTINURIA	Jun 1 2018	Jun 21 2018	27	TYPE 3 CLEAR/NORMAL
MF-MAC6/27M-PI	MACROTHROMBOCYTOPENIA	Jun 7 2018	Jun 21 2018	27	NORMAL

Other Genetic Testing

TEST FACILITY	TEST	DATE	AGE	RESULTS
OptiGen 17-2133	HYPERURICOSURIA (HUU)	Mar 14, 2018	25 Months	NORMAL
OptiGen 17-2133	DEGENERATIVE MYELOPATHY (DM)	Mar 13, 2018	25 Months	NORMAL
OFA Preliminary	ELBOW JOINTS – FLEXED LATERAL VIEW	May 5, 2017	14 Months	NEGATIVE FOR ELBOW DYSPLASIA
CVCA echocardiogram	ADVANCED CARDIAC DATABASE	Feb 8, 2018	23 Months	NORMAL (VALID FOR 1 YEAR) Morphologically Normal Mild increase in left ventricular outflow velocity (2.4m/s)



Sioning and a second seco			
	SHARON KAY JOHNSON PAIGE E, JOHNSON POIGE E, JOHNSON POIGE E, JOHNSON POIGE E, JOHNSON	HH Kellend In GLARILIR DVM. MS. DACR CORP OF VITTADAMY SERVICE	DR PAIGE EDWARD JOHNSON SHARNO VAY JOHNSON PO BOX 125 LEONARDTOWN, MD 20650
NORMAL		contractions that the sample provided way true the annual discriminal to also meadly	These multiple are bound on the introducty inspect them CPT/2006 and the among above. The CPA appliers frame lab results, but cannot warrant the annoticy of a
essure. Based on the laboratory results submitted, no evidence of thyroid disease was recognized.	Reservention the laboratory results submitted, n		RETIMALAT
DEAL The sense band with the optime of the sense in	5222017	The service income with the split is surrent or research of the distribution framework in the service of the se	2102315
MF-TH1722/14M-VPI	1876040	1464-01	112/10/0
H A Martin Operation	956000004202143	A had the first Operation	956000004202143
2/12/2016	NYPS00232426	ZTAZOTA	17-2133 Seventer 1
21	MASTIFF	21	MASTIFF
10520075504	JEARANS GENERAL BIO STUFF	restcoresw	JFARMS GENERAL BIG STUFF
www.dtaorg		ORTHOPEDIC FOUNDATION FOR ANIMALS, INC.	OKTHOPEDIC FOUN
GGUTELER DVM, MAL, DAVR			
HAV. Marina	124 m 2	Letterid in a DVM, ML, DACTR ETHENAT SERVICE	동송 왕국 문화
NORMAL - PRACTITIONER	DR PAIGE EDWARD JOHNSON SHARNS JOHNSON DBOX 125 JOHNSON FARMS LEONAHDTOWN, MD 20050	H Ketterid In BIR DVM. M. DACH OF VETBRAART SERVES	5
Areaura The results of the examination submitted to OFA indicate that no evidence of patellar luxation was recognized. MAN 0000051	DR PAICE EDWARD JOHNSON recognized. DR PAICE EDWARD JOHNSON SHARON KAY JOHNSON DR DR TARMS JOHNSON FARMS LEONARDTOWN, WD 20050	And and have be as and decoded A. K. L. Eller J. M. M. L. Dalling OF VETTABLIGHT REPORTS OF VETTABLIGHT REPORTS	0 50 55 20 0
FA indicate that no evidence of patellar haration was NORMAL - PRACTITIONER	EA2017 EA2017 Mature Mature The results of the examination submitted to O recognized. DR PANCE EDWARD JOHNSON SHARON KAY JOHNSON SHARON KA	AND A DECEMBER OF A DECEMBER O	0 55 25 24
An indicate that no evidence of patiellar haration was NORMAL - PRACTITIONER	1876040 Star2017 Freeton Freet	ART REAL AND	
A manual man and a manual and a	95600004202143 1876040 1876040 5472017 Farther Farther Markts The results of the examination submitted to O recognized. The results of the examination submitted to O recognized. De PANCE EDWARD JOHNSON Sciences De BOX 125 JOHNSON 20050 ECONAFOTOWN, MD 20050	Anterest Operation	
2122016 14 A manual and A M M & M M & M M A M M A M M A M M A M M A M M M M	95600004202143 1878040 1878040 1878040 5442017 5442017 For results of the examination submitted to O recognized. De Prvice EDWARD JOHNSON Frankson Frankson Frankson Frankson LEONARDTOWN, MD 20050	An Andrewson And Andrewson And Andrewson And Andrewson And Andrewson Andrews	
A MARCA CARACTIONER	MASTRFF 95600004202143 1876040 1876040 1876040 1876040 1876040 1876040 1876040 1876040 187604 187600	And	
Maccorrect Maccorrect Maccorrection Marcorrection Marcorection Marcorrection Marcorrection Marcorrection Marcorrec	STARKS GENERAL BID STUFF MASTIFF MASTIFF B5600004202143 B5600004202143 B5600004202143 B5600004202143 B560004202143 B560004202143 B560004202143 B5600004202143 B5600004202143 B5600004202143 B5600004202143 B5600004202143 B5600004202143 B5600004202143 B5600004202143 B5600004202143 B5600004000 B5600004000 B5600000000 B5600000000 B5600000000 B5600000000 B560000000000	And the second s	

MARRIER MARRIER	ADDITIC FOLDED FOLD
DIG POLICION FARMS GENERAL BIG STUFF MASTIFF MASTIFF 332553 332550 332553 332550 332553 332553 3325555 3325555 3325555 3325555 3325555 3325555 33255555 33255	ORTHOPEDIC FOUNI JEARINS GENERAL BIG STUFF MASTIFF MAS
pport 3278 Place Dive Suite One Am Adric (M stride USA wigner@retriencom Bood 457405 USA Careada Gender M Date of Birth 02/12/2016 Nose Not Provided Date of Birth 02/12/2016 Nose No Provided Date of Birth 02/12/2016 DisEASE TESULTS DisEAse of Birth 02/12/2016 DisEAse test resolution Date of Birth 02/12/2016	Die 0.007/018 Falligie inder die
VetGen DNA Analysis Report a Vegen ID 3010 Vegen ID 3010 Anima Harme Jarme General Big Stuff Gender M Reglatration WS50007601 966 000 004 202 143 Breed Matatif Color-Caat Nose Kina I Anno Jarme Oriental Big Stuff Reglatration WS50007601 966 000 422 143 Breed Matatif Color-Caat Nose Kinarch K & Dr Palge Johnson Gender M Color-Caat Nose Sharon K & Dr Palge Johnson Nose Sharon K & Dr Palge Johnson Nose Color-Caat No Sharon K & Dr Palge Johnson Status Resolationn, MD 20650 Leonardtown, MD 20650 Leonardtown, MD 20650 Leonardtown, MD 20550 Leonardtown, MD 20550 Loonardtown, MD 0001/2018	Date 0607/2018 Within twenty (20) calandar days aftar receipt of these test results describing for twenty (20) calandar days aftar receipt of these test results describing the reconstruction of the test. The entire VetCon. LLC. Terms and the purchase proce of the test. The entire VetCon. LLC. Terms and



Orthopedic Foundation for Animals Preliminary (Consultation) Report

JFARMS GENERAL BIG STUFF registered name

MASTIFF

956000004202143 tattoo/mcrochip/DNA profile

1876040 application number

film/case no(s)

WS53037501 registration number

M sex

2/12/2016 date of birth

14 age at evaluation in months

5/5/2017 date of report

feterinarial





A Not-For-Profit Organization

	DR PAIGE EDWARD JOHNSON
*	SHARON KAY JOHNSON
Owner	PO BOX 125
0	JOHNSON FARMS
	LEONARDTOWN, MD 20650

BANFIELD THE PET HOSPTIAL 2601 HOUSELY RD ANNAPOLIS, MD 21401

RADIOGRAPHIC EVALUATION OF PELVIC PHENOTYPE WITH RESPECT TO HIP DYSPLASIA * The study must be repeated when the animal is 24 months of age or older to qualify for an OFA number. EXCELLENT HIP JOINT CONFORMATION* BORDERLINE HIP JOINT CONFORMATION superior hip joint conformation as compared with other marginal hip joint conformation of indeterminate status with individuals of the same breed and age respect to hip dysplasia at this time - Repeat study in six months v GOOD HIP JOINT CONFORMATION* MILD HIP DYSPLASIA well formed hip joint conformation as compared with other radiographic evidence of minor dysplastic changes of the hip individuals of the same breed and age ioints FAIR HIP JOINT CONFORMATION* MODERATE HIP DYSPLASIA mnor irregularities of the hip joint conformation as compared well defined radiographic evidence of dysplastic changes of with other individuals of the same breed and age the hip joints SEVERE HIP DYSPLASIA radiographic evidence of marked dysplastic changes of the hip joints RADIOGRAPHIC FINDINGS HIP JOINTS . STANDARD VD VIEW ELBOW JOINTS - FLEXED LATERAL VIEW V ____negative for elbow dysplasia _____L v R subluxation remodeling of femoral head/neck **ELBOW DYSPLASIA** osteparthritis/degenerative joint disease Grade I shallow acetabula Grade II acetabular rim/edge change Grade III unilateral pathology left. right transitional vertebra RADIOGRAPHIC FINDINGS spondylosis degenerative joint disease (DJD) panosteitis ununited anconeal process (UAP) other fragmented coronoid process (FCP) Keller osteochondrosis - DUM Consultation by

G.G. KELLER, DVM, MS, DACVR CHIEF OF VETERINARY SERVICES

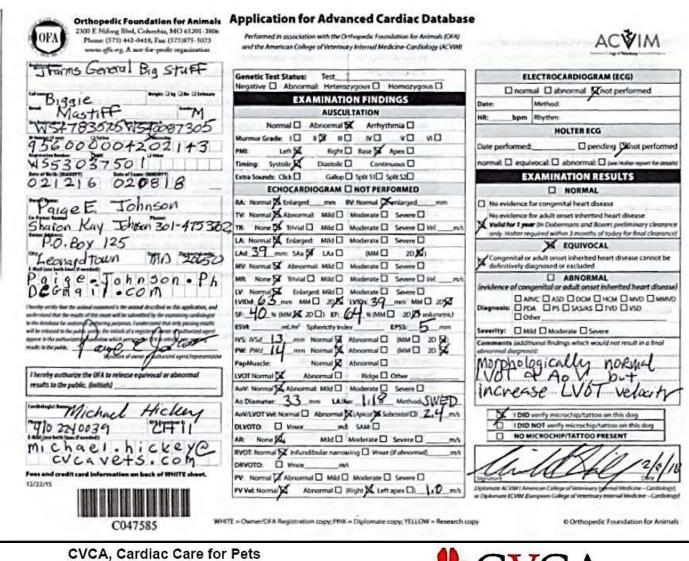

CVCA, Cardiac Care for Pets 808 Bestgate Rd. Annapolis MD 21401 Phone: (410) 224-0039 Fax: (410) 224-3735 Email: cvcaannapolis@cvcavets.com www.cvcavets.com

Client: Paige/Sharon Kay Johnson Co-owner: Johnson Farms Patient name: General Species: Canine Breed: English Mastiff Sex: M Age: 2 years old Weight: 98kg. / 216.05 lbs CVCA Cardiac Care for Pets

Primary Care Veterinarian: James Camilliere Primary Care Hospital: Banfield - Annapolis Phone: (410) 266-7170 ext: Fax: (410) 224-3493 Email:

OFA - Auscultation Report Exam Date: 02/08/2018

Diagnosis

- Echocardiogram showed mild increase in left ventricular outflow velocity (2.4m/s)
- Equivocal for subaortic stenosis
- Apparently healthy